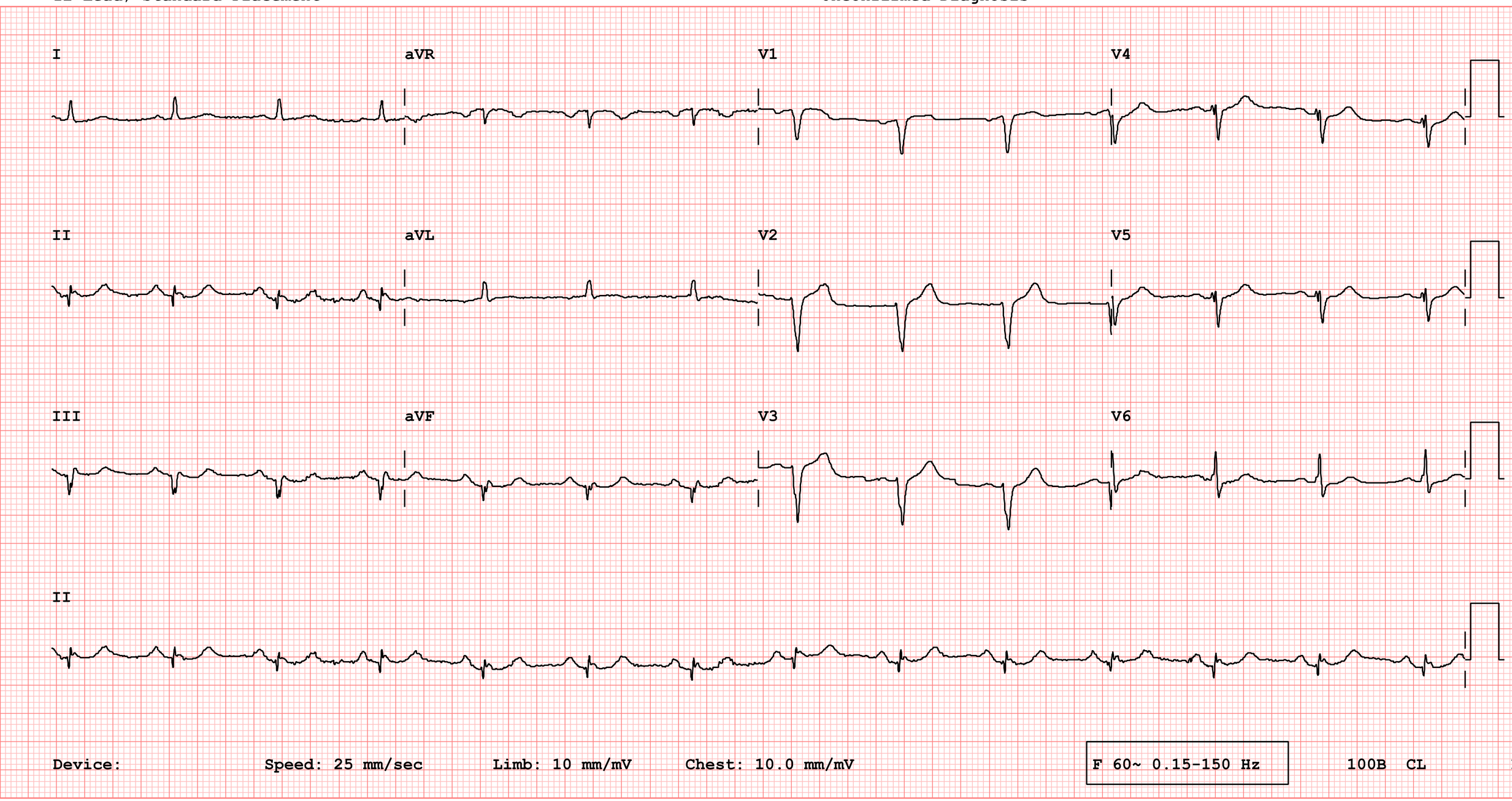
GURRAPU SOMASHEKARAM 20/06/2021 12:19:28

77 Years Male SRINIVASA HEART CENTRE,HNK,WGL.

Rate	81	. SINUS RHYTHM	normal P axis, V-rate 50- 99
RR	741	. ANTERIOR INFARCT, OLD	Q >40mS, abnormal ST-T, V2-V5
PR	157		
QRSD	98		
QT	350		
QTcB	407		
QTcF	387		
--AXIS--			
P	76		
QRS	-9		
T	64		

- ABNORMAL ECG -

12 Lead; Standard Placement Unconfirmed Diagnosis



Device: Speed: 25 mm/sec Limb: 10 mm/mV Chest: 10.0 mm/mV F 60~ 0.15-150 Hz 100B CL P?